

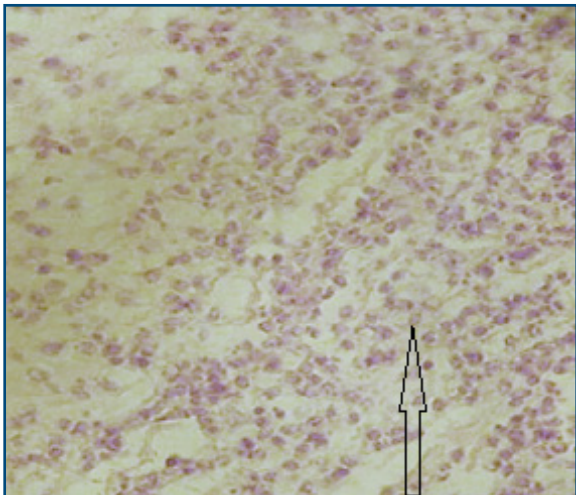


Figure 1. *Neuroparenchymal lesions from infiltration of lymphomononuclear cells (Hematoxylin and Eosin stain; 40× Objec.).*